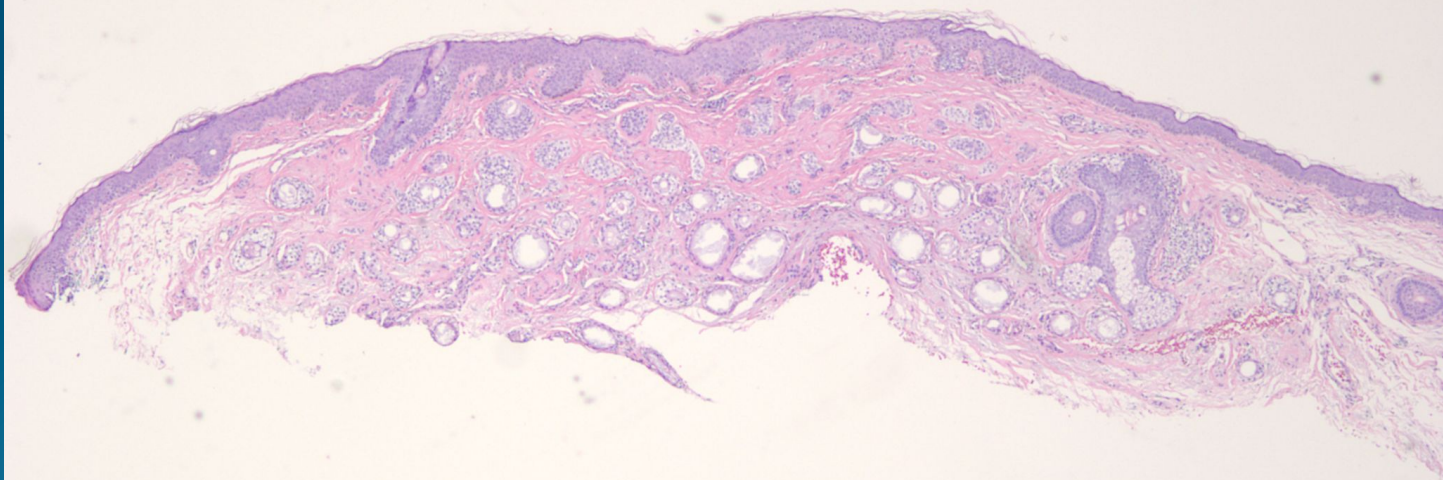
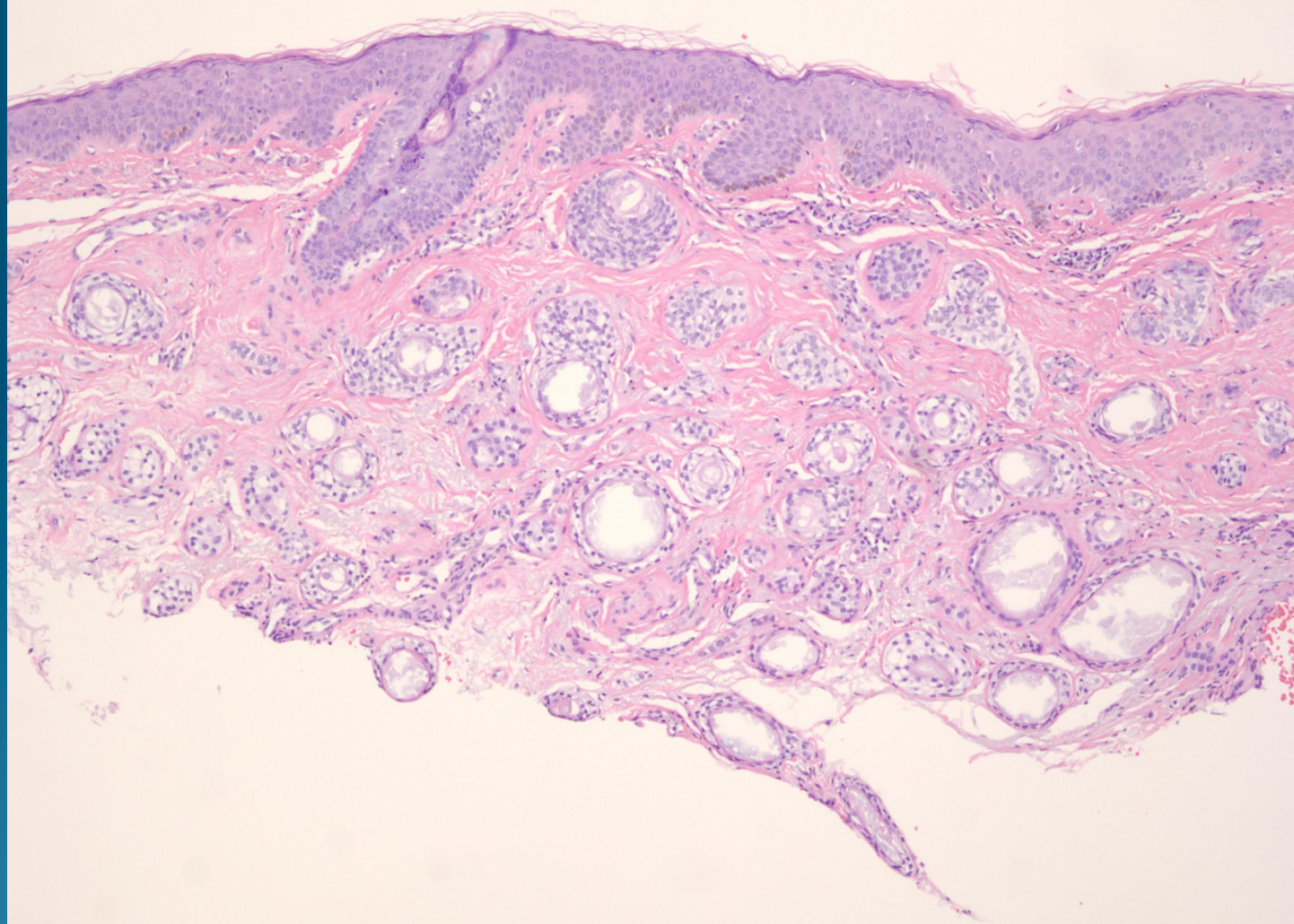
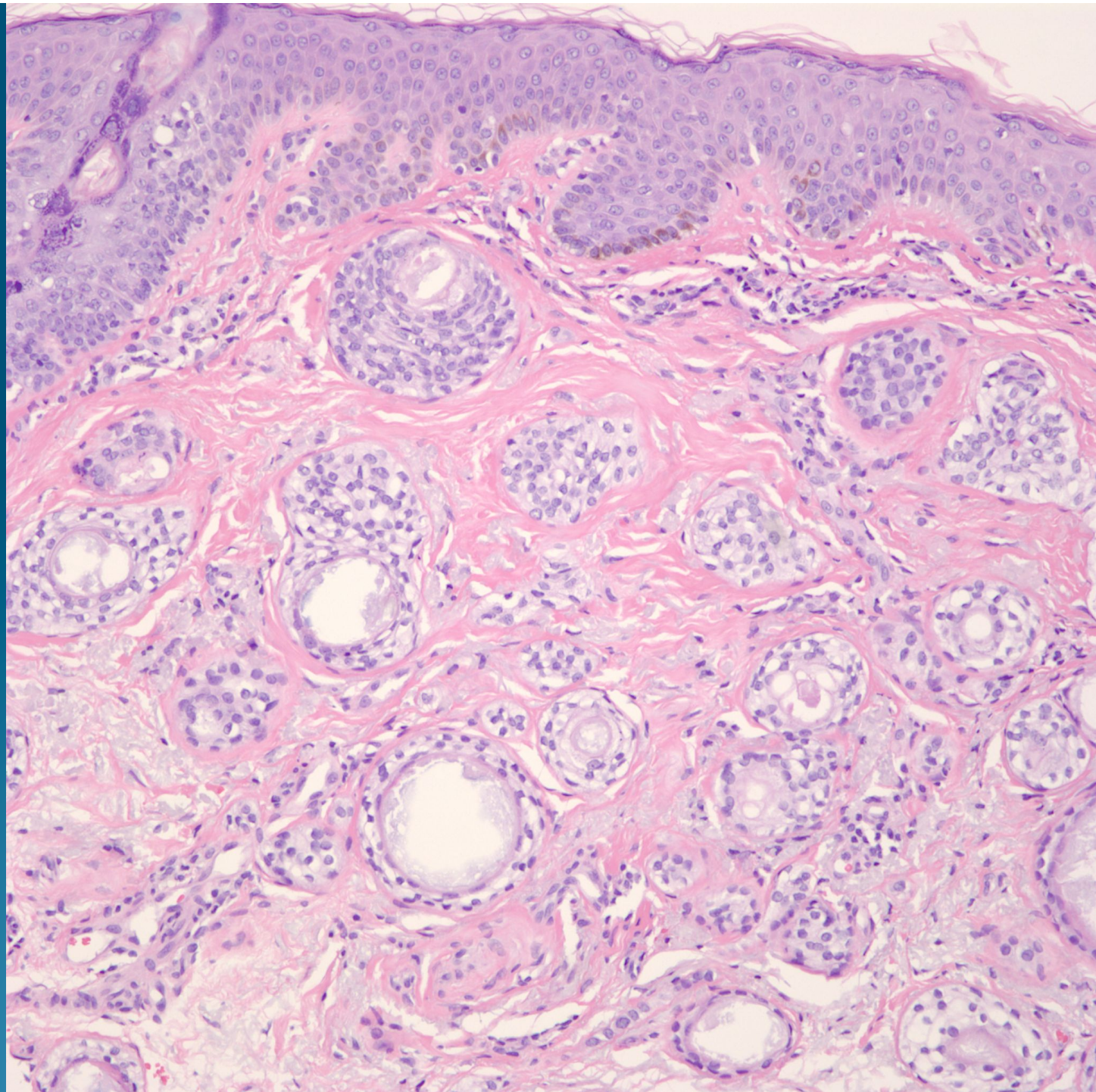
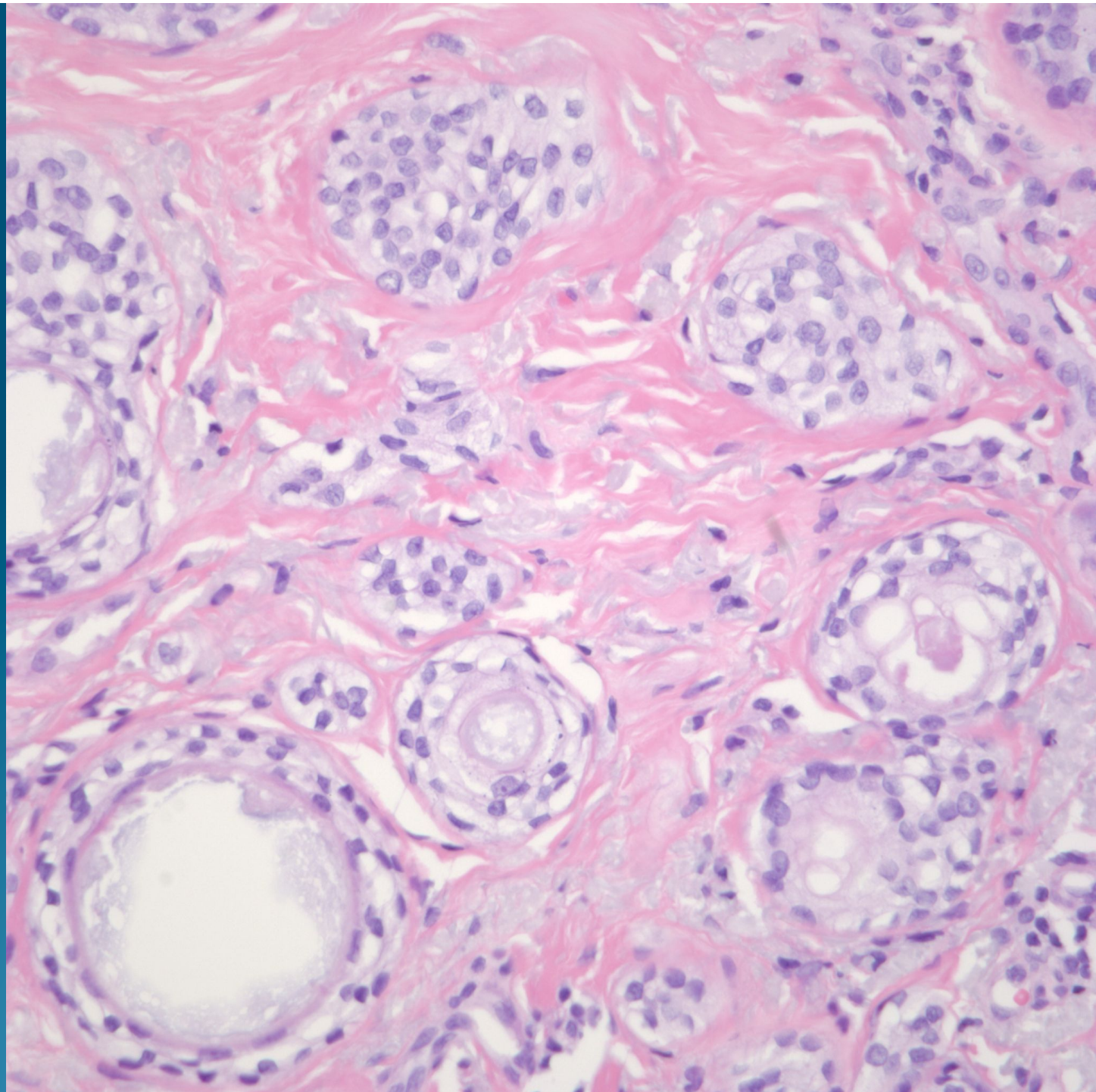










What is the best diagnosis?

- A. Clear cell hidradenoma
- B. Trichoadenoma
- C. Proliferating pilar tumor
- D. Trichoepithelioma
- E. Clear cell syringoma

Clear Cell Syringoma

Comma
Shaped
Ducts with
Clear
cytoplasm

Sclerotic
stroma

Rule out
Under-
lying
Diabetes
mellitus

